



ASO VISUAL ABSTRACT

ASO Visual Abstract: Bovine Pericardial Graft for Portomesenteric Reconstruction During Robotic Pancreatoduodenectomy

Marcel Autran C. Machado, MD, FACS, Bruno V. Mattos, MD, Murillo Macedo Lobo Filho, MD, Augusto C. Carvalho, MD, and Fabio Makdissi, MD

Nove de Julho Hospital, São Paulo, Brazil

Our published video (<https://doi.org/10.1245/s10434-023-14293-7>) displays the procedure of robotic portomesenteric reconstruction with bovine pericardial graft during pancreatoduodenectomy in a patient with ductal adenocarcinoma of the pancreas. A bovine pericardial graft is useful

for reconstruction and is readily available, eliminating the need to harvest an autologous vein or use synthetic grafts.^{7,8} This procedure can be safely performed with the robotic platform. This video can help oncologic surgeons to perform this complex procedure.



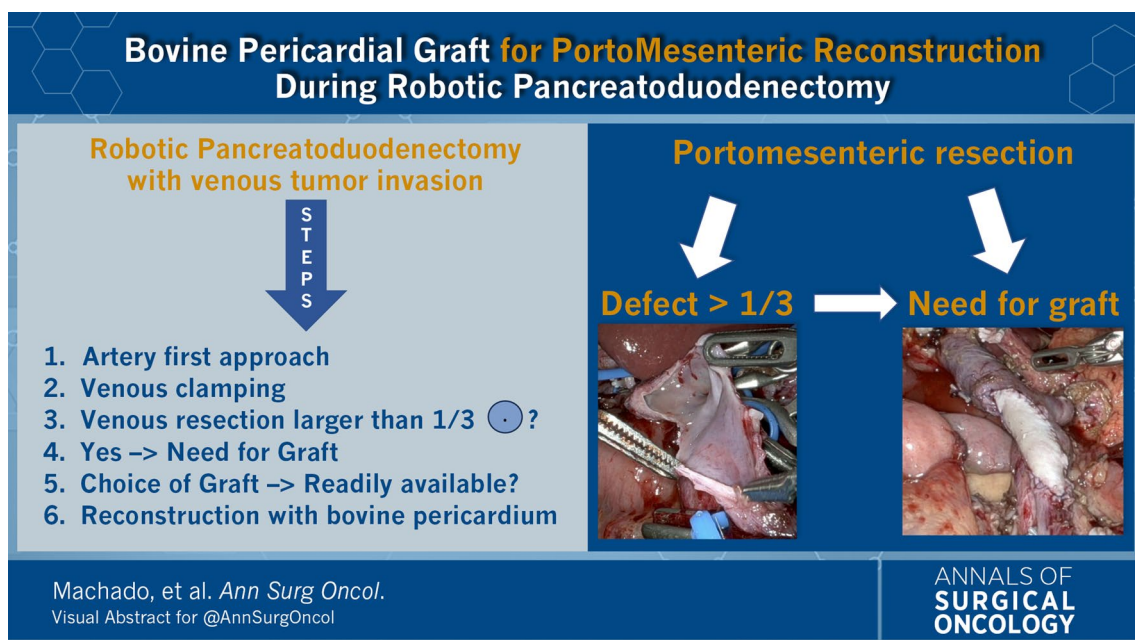

Publisher's Note Springer Nature remains neutral with regard to jurisdictional claims in published maps and institutional affiliations.